



Jérôme Parra

Case 2:

Left Partial Nephrectomy

- 82 year-old man
- BMI = 24
- Past medical history:
 - Prostate cancer 11 years ago (last PSA: 0.07ng/mL)
 - Appendicectomy
- No treatment
- Asymptomatic
- GFR: 126mL/mn

Case 2: Left Partial Nephrectomy



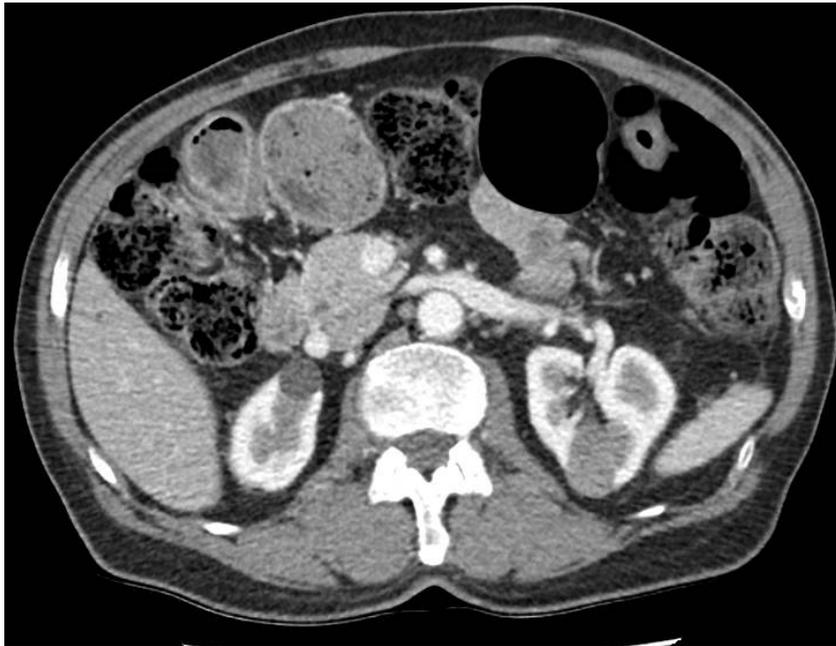

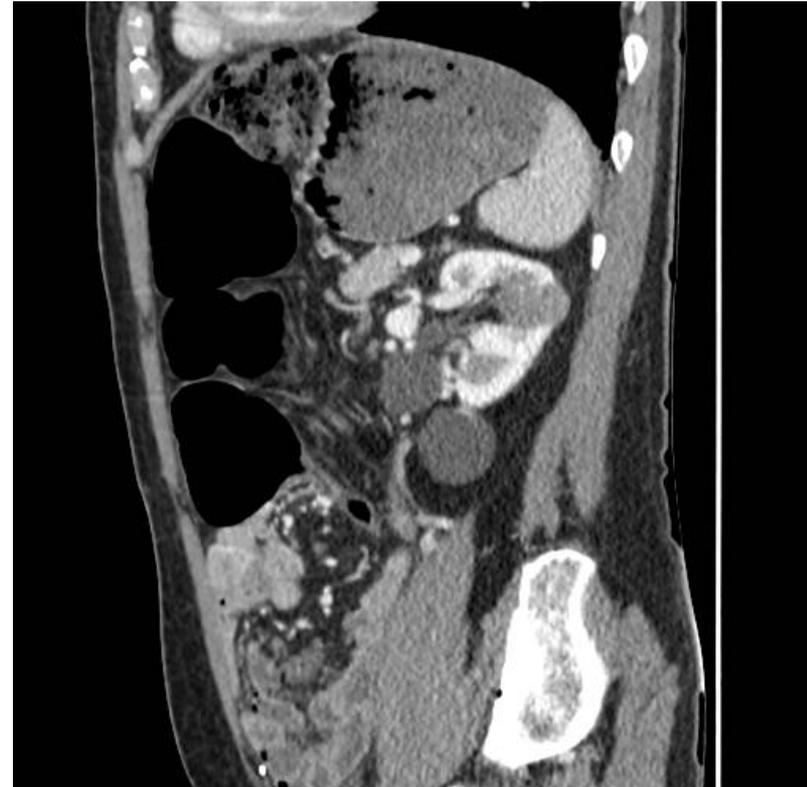

R.E.N.A.L. Score: 9p