



Alex Mottrie

# Case 1: Right Partial Nephrectomy

- 62 year-old man
- BMI : 22
- Past medical history:
  - Heart attack in 2003
  - Inguinal hernia repair
  - Epilepsy
- Treatments:
  - Acebutolol, Perindopril, Acetylsalicylic acid, Omeprazole, Atorvastatin
- Asymptomatic
- GFR = 81ml/mn
- Oncogenetic testing in progress

# Case 1: Right Partial Nephrectomy



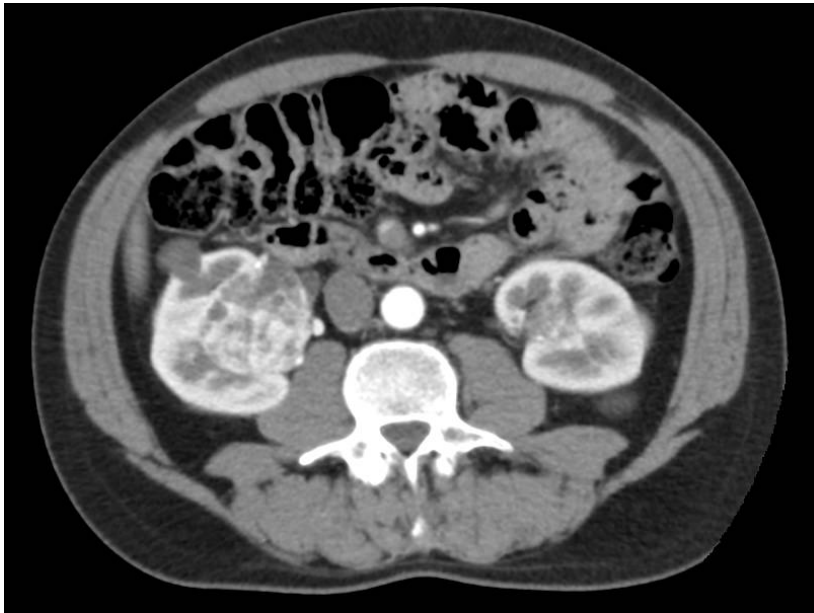

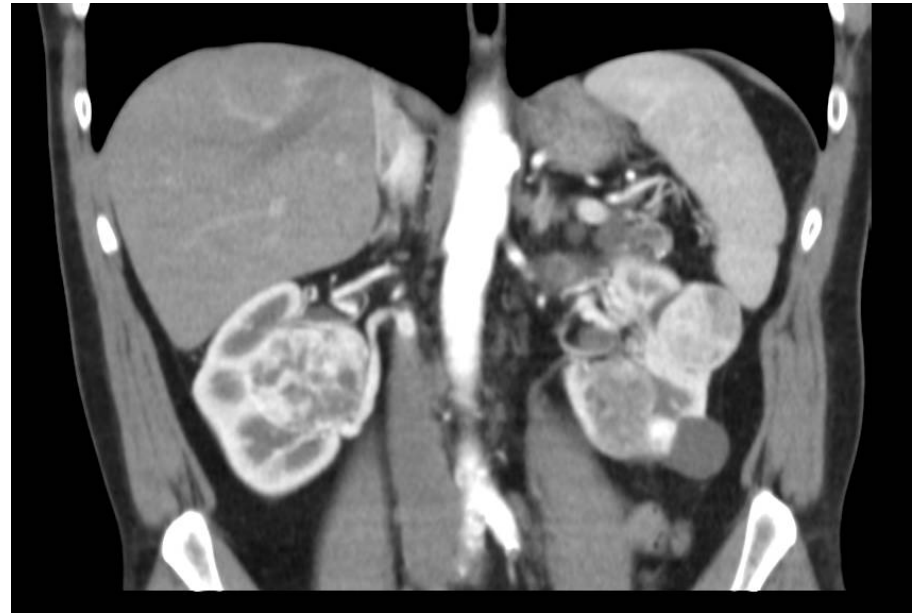

R.E.N.A.L. Score: 11xh